Calcinosis Cutis: Critical Review

Angel Fernandez-Flores

Service of Cellular Pathology, Clinica Ponferrada, Ponferrada, Spain

Corresponding author:

Angel Fernandez-Flores, MD, PhD S. Patología Celular Clinica Ponferrada Avenida Galicia 1 24400 Ponferrada Spain qpyauflowerlion@terra.es

Received: August 25, 2009. Accepted: December 3, 2010. **SUMMARY** The most widely accepted classification of calcinosis cutis is reviewed and several aspects of it are examined. The main point of our criticism is that entities from different groups overlap. Also, the classification mixes etiopathogenic criteria with morphological or semiologic ones. Moreover, the role of the dermatopathologist is limited many times, since only generic information under the diagnosis "calcinosis cutis" is given to the clinician. Taking these into account, we introduce a possible morphological classification of calcinosis cutis, based on the pattern of the cutaneous deposits.

KEY WORDS: calcinosis cutis, metastatic calcinosis, dystrophic calcinosis, calcinosis classification

INTRODUCTION

The most widely accepted classification of calcinosis cutis is based on pathogenic concepts. It does not offer a wide scope to the dermatopathologist to help the clinician; on many occasions, the former can just confirm that the deposit is consistent with calcium. This contrasts with some classifications of other cutaneous deposits, which sometimes include some morphological aspects.

In this report, several weak aspects of this classification are depicted and a possible alternative one is presented, with special reference to the morphological patterns.

Current classification of calcinosis

Traditionally, three types of calcinosis cutis have been distinguished: metastatic, dystrophic, and idiopathic. Some add a fourth type called iatrogenic (1,2).

Metastatic calcinosis is secondary to hypercalcemia (3) or hyperphosphatemia (4). Therefore, calcium serum levels can be increased or decreased.

Dystrophic calcinosis usually occurs in the dermis, which has previously been damaged. In the physiopathology of the disease, damage to the elastic fibers has been proposed (3). The deposit can be localized, for example, in cutaneous tumors (Fig. 1), cysts, local traumas (Fig. 2) (5-8), burns (9), or frostbite (10). Occasionally, percutaneous penetration has been suggested as the pathogenic mechanism (11).

On the contrary, it can be widespread in conditions such as dermatomyositis (12-16), scleroderma (6,17), lupus erythematosus (18-21), pseudoxanthoma elasticum (22-25), or in Ehlers-Danlos syndrome (26), just to mention some examples. Herpes infection is a rare cause of this widespread type of calcinosis (27). In some publications, when dystrophic calcification is widespread, it is catalogued as "calcinosis universalis" (1), a term that some prefer to use only for widespread idiopathic calcinosis (28).

The term **idiopathic calcinosis** is used for cases in which there is no identifiable underlying cause, or the

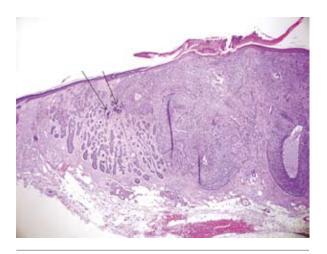

Figure 1. Calcium deposits in a case of trichoblastic (basal cell) carcinoma with peripheral trichoblastoma (HE; x4).

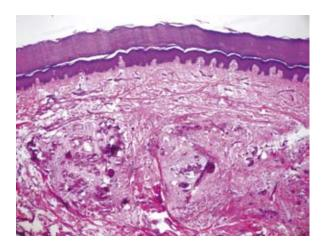

Figure 2. Dystrophic calcification on the knee of a 57-year-old woman, due to local traumatism (HE; x10).

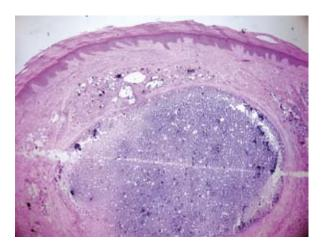

Figure 3. Subepidermal calcified nodule in the left shoulder of a 52-year-old woman (HE; x4).

cause is obscure. It can be localized, as in familial tumoral calcinosis (29), subepidermal calcified nodule (Fig. 3) (30-33), dermal calcinosis and idiopathic calcinosis of the scrotum (Fig. 4) (6,34,35). There is also a generalized form that is known as calcinosis universalis.

The term **iatrogenic calcinosis** is commonly used for cases that follow the intravenous administration of calcium chloride and gluconate with extravasation (2,28,36-40). Nevertheless, this group also includes any calcinosis cutis induced by a iatrogenic cause. Therefore, causes and mechanisms as varied as the application of calcium chloride electrode paste (41-43), heel sticks in the neonatal period (5,44-47), or tumoral lysis due to hypercalcemia (48-52) can lead to this type of calcinosis.

CRITICISM ON THE CLASSIFICATION OF CALCINOSIS

Some criticism on etiopathogenic aspects

To summarize, this classification is based on the etiopathogenic background, i.e. a cause that may be metabolic, traumatic, iatrogenic, or unknown. However, one specific case can have more than one cause. In some cases of calcinosis cutis, for instance, more than one type of mechanism may be involved (53). Dystrophic and metabolic causes involved in the same case are not rare (54). There is a report on calcinosis cutis universalis (idiopathic *a priori*) associated with systemic lupus erythematosus (hypothesized as dystrophic) (55).

latrogenic calcinosis commonly refers to cases due to the intravenous administration of calcium chloride and gluconate with extravasation (28). Nevertheless, there are cases of dystrophic calcinosis in neonates following a single heel stick (5,44-47). Although dystrophic, this type is iatrogenic as well. Something similar happens with dystrophic calcinosis due to chronic needle trauma in patients with diabetes (56), which could be considered iatrogenic as well as dystrophic. The iatrogenic type of calcinosis in tumoral lysis is due to hypercalcemia, therefore, metastatic.

On the other hand, there are cases of cutaneous calcinosis following liver transplantation (57), which could therefore be considered as iatrogenic. Nevertheless, their pathogenic mechanism is unknown and some claim that it is dystrophic, while others claim it to be metastatic (57). However, since the ultimate mechanism remains "obscure", it would fit the definition of idiopathic.

Figure 5 shows an example of calcification on the post-mastectomy scar; although dystrophic, it could also be considered introgenic.

The most complicated example of this interaction among several etiopathogenic mechanisms was a case of calcinosis in an 8-year-old patient (53) with a hyperphosphatemic stage due to the tumor lysis syndrome (metastatic). The patient developed calcification over a previous lesion of ecthyma gangrenosum (dystrophic), probably induced by an intravenous infusion of calcium gluconate (iatrogenic).

The fact that there are cases that are at the same time "several types of calcinosis" does not fit well any classification, where an entity should really be in one or in another group. Moreover, regarding the group of idiopathic calcinosis, the "unknown" reflects the lack of knowledge. Therefore, it is a concept that has been established from negative rather than positive connotations.

On the other hand, each group in the current classification has several subgroups, which are distinguished by criteria other than the physiopathologic ones, such as the location ("of scrotum"). Nonetheless, idiopathic calcinosis has not only been described in the scrotum, but in other genital areas such as the penis (58-60), or the vulva (61). Furthermore, in the literature, cases catalogued as "idiopathic calcinosis" have been described on the knee (62), or the neck (63). Although some have considered this type of calcinosis as secondary to epidermal cysts (64), immunohistochemical studies have failed to find cytokeratin deposits in the dermal tissue immediately adjacent to calcium deposits (65). On the penis, they have been considered as secondary to trauma or La Peyronie"s disease. Again, it is incompatible in a way with the designation "idiopathic".

Furthermore, many cases of familial tumoral calcinosis are no longer idiopathic, since genetic alterations under this condition are being identified. While in some cases, the genetic alteration causes hyperphosphatemia (66-68), in some others there is normophosphatemia (69). The latter is thought to be due to alterations in some genes involved in the regulation of extraosseous calcification (69). Therefore, while some should be placed in the group of metastatic calcinosis, some others might be dysthrophic.

Criticism on clinical aspects

The current classification of calcinosis mixes some clinical descriptions with etiopathogenic terms. For instance, terms as tumoral, scrotal, localized, or widespread describe locations, clinical appearance of the lesions or their distribution. The term "tumoral calcinosis" is found in the literature many times to refer to any large deposits of periarticular calcium. Nevertheless, strictly speaking, it should only refer to the entity

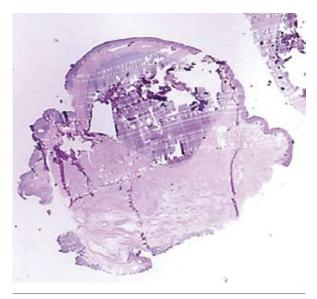

Figure 4. Calcinosis of scrotum in a 55-year-old man (HE; x2.5).

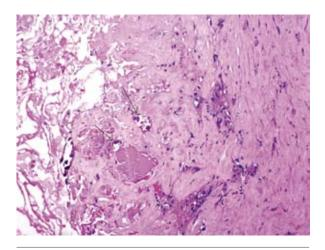

Figure 5. Calcification on the post-mastectomy scar in a 61-year-old woman. Although this type could be considered dystrophic, it could also be considered iatrogenic.

Non-calcified blood vessels in spite of the proximity of massive calcification (HE; x40).

described by Giard in 1898 (70) and by Duret in 1899 (71). To avoid this, some tried to distinguish between primary and secondary tumoral calcinosis (the former being either normophosphatemic or hyperphosphatemic) (72). This has, however, been strongly criticized by others (73).

Calcinosis universalis is a term meaning a wide extension of calcium deposits. It is commonly included in the group of idiopathic calcinosis, since the cause is not known many times. Some have hypothesized that some cases could be associated with

dermatomyositis that failed to be diagnosed in an acute phase (28,74). Nevertheless, there are cases of calcinosis universalis associated with well documented dermatomyositis (1), and therefore they are included in the group of dystrophic calcinosis.

Some new types of calcinosis have been described in the last decades. For instance, milia-type calcinosis was first described in 1978 (75). The term is based on the clinical aspect, resembling milia (76). Some cases are related to Down"s syndrome and premature aging has been suggested as a pathogenic mechanism (75). Nevertheless, since the cause is unknown, it would form part of the wide idiopathic group.

A classification of calcinosis from dermatopathologists?

What a dermatopathologist observes in a biopsy sample of any type of calcinosis are calcium deposits. Most times, the use of special stains is not even necessary for the diagnosis (Fig. 6). Some other findings, which explain such a deposit, can sometimes be recorded. For instance, a cyst or carcinoma would mostly explain the case as secondary dystrophic deposits.

Although calcium deposits always have the same aspect irrespective of the cause, the pattern of deposits varies depending on the cause. For instance, a deposit in arterial walls carries an ominous meaning many times, since it can be found in calciphylaxis, a life-threatening disease in patients with end-stage renal disease on dialysis (77). It has also been described in other circumstances such as cirrhosis (78), primary hyperparathyroidism (79-82), or malignancies (83-86). Therefore, since calciphylaxis can sometimes present

in patients with preserved renal and parathyroid functions (87,88), the information from our reports can be the first data to trigger an alarm. Alerting the clinician on such a finding can lead to prompt treatment of the condition, which would otherwise be just interpreted as dystrophic or idiopathic calcinosis. Moreover, benign nodular calcification is a common condition in patients with chronic renal disease. Calciphylaxis is associated with high mortality, i.e. 1-year survival rate of 45% and 5-year survival rate of 35% (89-92).

On the other hand, it should be noted that calciphylaxis refers to the arteries; calcification of vein walls has been described as an iatrogenic effect of the administration of calcium chloride and sodium bicarbonate through a scalp vein needle (37). Venous calcification can also be seen in many organs as part of the aging process (Fig. 7).

Many times, a report of calcinosis cutis is followed by a study of the patient calcium metabolism. Metastatic calcinosis usually presents as a nodular (Fig. 8) or tumoral pattern (Fig. 9), with or without subcutaneous involvement. This pattern requires metabolic investigation. It is also a pattern found in connective tissues diseases. Therefore, clinical history can be oriented in this sense.

Tumoral pattern is seen in tumoral calcinosis, therefore, genetic investigations in the appropriate clinical context might be suggested when this pattern is found. On the contrary, idiopathic calcinosis due to extravasation of injected calcium products follows a widespread pattern (2,93), as it would be expected with a substance dissecting the connective tissue bundles.

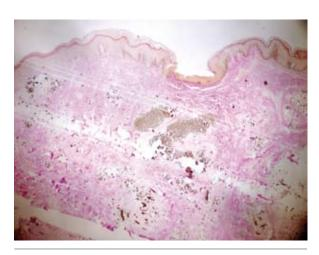

Figure 6. Von Kossa histochemichal staining showing calcium deposits in brown (HE; x2.4).

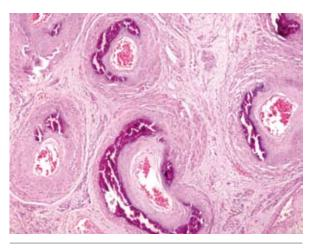

Figure 7. Venous calcification in the myometrium of a 75-year-old woman. This phenomenon is commonly seen as part of aging (HE; x40).

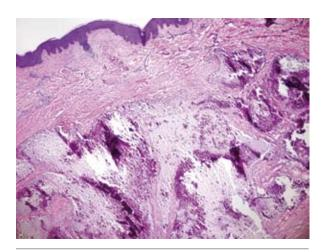

Figure 8. Nodular pattern of calcification found on the right buttock of a 75-year-old woman (HE, x10).

Following these observations, a classification based on the morphological pattern of deposits could be as follows:

- without vascular involvement
 - small scattered deposits (Fig. 10 top, left)
 - Examples: calcinosis accompanying some tumors, cysts, local traumas
 - nodular and granular (Fig. 10 bottom, left)
 - Examples: idiopathic calcinosis of scrotum; calcified subepidermal nodule; milia-type calcinosis; connective tissue diseases (early)
 - tumoral (Fig. 10 bottom, right)
 - Examples: calcinosis of metabolic disorders; tumoral calcinosis; connective tissue diseases es (advanced).
 - widespread dermal deposits (Fig. 10 top, right)
 - Examples: calcinosis cutis due to extravasation of calcium products
- with vascular involvement
 - calciphylaxis

We believe that this type of classification, or a similar one, simplifies the morphological information given to the clinician. It is also clear regarding the clinical action to follow.

The examples given in each group are, nevertheless, just examples. Some cases of calcification accompanying malformations or tumors, for instance, presented a nodular pattern (94). In such cases, morphological evidence of the subjacent malformation gives the clue.

At least, the overlapping between the groups, if any, is for sure much less than with the current classification.

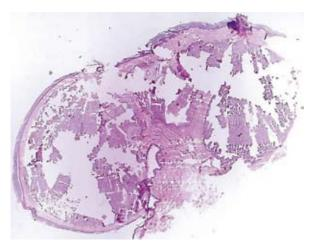

Figure 9. Tumoral pattern of calcification found on the shoulder of a 75-year-old woman (a different patient to the one presented in Fig. 8) (HE; x2.5).

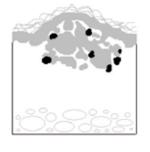







Figure 10. The four recognized patterns in this classification: small deposits (top left); widespread (top right); nodular (bottom left); and tumoral (bottom right).

References

- 1. Walsh JS, Fairley JA. Calcifying disorders of the skin. J Am Acad Dermatol 1995;33:693-710.
- 2. Moss J, Syrengelas A, Antaya R, Lazova R. Calcinosis cutis: a complication of intravenous administration of calcium gluconate. J Cutan Pathol 2006;33 Suppl 2:60-2.

- 3. Cochran RJ, Wilkin JK. An unusual case of calcinosis cutis. J Am Acad Dermatol 1983;8:103-6.
- 4. Raimer SS, Archer ME, Jorizzo JL. Metastatic calcinosis cutis. Cutis 1983;32:463-5, 483.
- 5. Sell EJ, Hansen RC, Struck-Pierce S. Calcified nodules on the heel: a complication of neonatal intensive care. J Pediatr 1980;96:473-5.
- 6. Ellis IO, Foster MC, Womack C. Plumber"s knee: calcinosis cutis after repeated minor trauma in a plumber. Br Med J (Clin Res Ed) 1984;288:1723.
- 7. Pitt AE, Ethington JE, Troy JL. Self-healing dystrophic calcinosis following trauma with transepidermal elimination. Cutis 1990;45:28-30.
- 8. Lee HW, Jeong YI, Suh HS, Lee MW, Choi JH, Moon KC, *et al*. Two cases of dystrophic calcinosis cutis in burn scars. J Dermatol 2005;32:282-5.
- 9. Coskey RJ, Mehregan AH. Calcinosis cutis in a burn scar. J Am Acad Dermatol 1984;11:666-8.
- 10. Larson PL, Weinstock MA, Welch RH. Calcification of the auricular cartilage: a case report and literature review. Cutis 1992;50:55-7.
- 11. Wheeland RG, Roundtree JM. Calcinosis cutis resulting from percutaneous penetration and deposition of calcium. J Am Acad Dermatol 1985;12:172-5.
- 12. Gushi A, Kanekura T, Mochitomi Y, Kawabata H, Kanzaki T. Pseudoxanthoma elasticum (PXE)-like calcification in adult dermatomyositis. J Dermatol 2002;29:423-6.
- 13. Jat KR, Singh S. Calcinosis in juvenile dermatomyositis. Indian Pediatr 2008;45:784.
- 14. Lobo IM, Machado S, Teixeira M, Selores M. Calcinosis cutis: a rare feature of adult dermatomyositis. Dermatol Online J 2008;14:10.
- 15. Wu JJ, Metz BJ. Calcinosis cutis of juvenile dermatomyositis treated with incision and drainage. Dermatol Surg 2008;34:575-7.
- 16. Kavala M, Sudogan S, Can B, Zindanci I, Kuru I, Beyhan S, *et al.* An extremely severe case of cutaneous calcinosis complicating adult dermatomyositis. Clin Exp Dermatol 2009;34:115-6.
- 17. Vereecken P, Stallenberg B, Tas S, de Dobbeleer G, Heenen M. Ulcerated dystrophic calcinosis cutis secondary to localised linear scleroderma. Int J Clin Pract 1998;52:593-4.
- 18. Simons-Ling N, Schachner L, Penneys N, Gorman H, Zillereulo G, Strauss J. Childhood systemic lupus erythematosus. Association with pancreatitis, subcutaneous fat necrosis, and calcinosis cutis. Arch Dermatol 1983;119:491-4.
- 19. Johansson E, Kanerva L, Niemi KM, Välimäki MM. Diffuse soft tissue calcifications (calcinosis cutis)

- in a patient with discoid lupus erythematosus. Clin Exp Dermatol 1988;13:193-6.
- 20. Rothe MJ, Grant-Kels JM, Rothfield NF. Extensive calcinosis cutis with systemic lupus erythematosus. Arch Dermatol 1990;126:1060-3.
- 21. Yamamoto T, Furuhata Y, Tsuboi R. Lipomembranous changes and calcification associated with systemic lupus erythematosus. Clin Exp Dermatol 2007;32:278-80.
- 22. Reeve EB, Neldner KH, Subryan V, Gordon SG. Development and calcification of skin lesions in thirty-nine patients with pseudoxanthoma elasticum. Clin Exp Dermatol 1979;4:291-301.
- 23. Nikko AP, Dunningan M, Cockerell CJ. Calciphylaxis with histologic changes of pseudoxanthoma elasticum. Am J Dermatopathol 1996;18:396-9.
- 24. Buka R, Wei H, Sapadin A, Mauch J, lebwohl M, Rudikoff D. Pseudoxanthoma elasticum and calcinosis cutis. J Am Acad Dermatol 2000;43:312-5.
- Federico A, Weinel S, Fabre V, Callen JP. Dystrophic calcinosis cutis in pseudoxanthoma elasticum. J Am Acad Dermatol 2008;58:707-10.
- 26. Black AS, Kanat IO. A review of soft tissue calcifications. J Foot Surg 1985;24:243-50.
- 27. Beers BB, Flowers FP, Sherertz EF, Selden S. Dystrophic calcinosis cutis secondary to intrauterine herpes simplex. Pediatr Dermatol 1986;3:208-11.
- 28. McKee PH, Calonje E, Granter SR. Calcicosis cutis. In: McKee PH, Calonje E, Granter SR, eds. Pathology of the skin with clinical correlations. Philadelphia, PA: Elsevier Mosby; 2005. pp. 595-600.
- 29. Pursley TV, Prince MJ, Chausmer AB, Raimer SS. Cutaneous manifestations of tumoral calcinosis. Arch Dermatol 1979;115:1100-2.
- Weigand DA. Subepidermal calcified nodule. Report of a case with apparent hair follicle origin. J Cutan Pathol 1976;3:109-15.
- 31. Plott T, Wiss K, Raimer SS, Solomon AR. Recurrent subepidermal calcified nodule of the nose. Pediatr Dermatol 1988;5:107-11.
- 32. Kantor GR, Olivo MP. Subepidermal calcified nodule in an octogenarian. Arch Dermatol 1989;125:1438-9.
- 33. Won JH, Ahn SK, Lee SH. Subepidermal calcified nodule of the ear in a child with hair follicle nevus. Int J Dermatol 1994;33:505-6.
- 34. Malhotra R, Franks S, Bhawan J. Idiopathic calcinosis of the scrotum. Cutis 1981;27:396-8.
- 35. Moskovitz B, Bolkier M, Ginesin Y, Levin DR, Bassan L. Idiopathic calcinosis of scrotum. Eur Urol 1987;13:130-1.

- 36. Hironaga M, Fujigaki T, Tanaka S. Cutaneous calcinosis in a neonate following extravasation of calcium gluconate. J Am Acad Dermatol 1982;6:392-5.
- 37. Speer ME, Rudolph AJ. Calcification of superficial scalp veins secondary to intravenous infusion of sodium bicarbonate and calcium chloride. Cutis 1983:32:65-6.
- 38. Goldminz D, Barnhill R, McGuire J, Stenn KS. Calcinosis cutis following extravasation of calcium chloride. Arch Dermatol 1988;124:922-5.
- 39. Ahn SK, Kim KT, Lee SH, Hwang SM, Choi EH, Choi S. The efficacy of treatment with triamcinolone acetonide in calcinosis cutis following extravasation of calcium gluconate: a preliminary study. Pediatr Dermatol 1997;14:103-9.
- 40. Domizio S, Puglielli C, Barbante E, Sabatino G, Amerio P, Artese O, *et al.* Calcinosis cutis in a newborn caused by minimal calcium gluconate extravasation. Int J Dermatol 2006;45:1439-40.
- 41. Wiley HE 3rd, Eaglstein WE. Calcinosis cutis in children following electroencephalography. JAMA 1979;242:455-6.
- 42. Johnson RC, Fitzpatrick JE, Hahn DE. Calcinosis cutis following electromyographic examination. Cutis 1993;52:161-4.
- 43. Puig L, Rocamora V, Romaní J, Saavedra M, Alomar A. Calcinosis cutis following calcium chloride electrode paste application for auditory-brainstem evoked potentials recording. Pediatr Dermatol 1998;15:27-30.
- 44. Leung A. Calcification following heel sticks. J Pediatr 1985;106:168.
- 45. Cambiaghi S, Restano L, Imondi D. Calcified nodule of the heel. Pediatr Dermatol 1997;14:494.
- 46. Williamson D, Holt PJ. Calcified cutaneous nodules on the heels of children: a complication of heel sticks as a neonate. Pediatr Dermatol 2001;18:138-40.
- 47. Rho NK, Youn SJ, Park HS, Kim WS, Lee ES. Calcified nodule on the heel of a child following a single heel stick in the neonatal period. Clin Exp Dermatol 2003;28:502-3.
- 48. Ballard HS, Marcus AJ. Hypercalcemia in chronic myelogenous leukemia. N Engl J Med 1970;282:663-6.
- 49. Lestringant GG, Masouyé I, El-Hayek M, Girardet C, Révész T, Frossard PM. Diffuse calcinosis cutis in a patient with congenital leukemia and leukemia cutis. Dermatology 2000;200:147-50.
- 50. Tan AW, Ng HJ, Ang P, Goh YT. Extensive calcinosis cutis in relapsed acute lymphoblastic leukaemia. Ann Acad Med Singapore 2004;33:107-9.

- 51. Goff HW, Grimwood RE. A case of calciphylaxis and chronic myelomonocytic leukemia. Cutis 2005;75:325-8.
- 52. Samdani A. Calcinosis cutis: a rare complication of chronic myeloid leukemia. Ann Saudi Med 2006;26:62-4.
- 53. Rodríguez-Cano L, García-Patos V, Creus M, Bastida P, Ortega JJ, Castells A. Childhood calcinosis cutis. Pediatr Dermatol 1996;13:114-7.
- 54. Taylor EN, Henderson JM, Rennke HG, Magee CC. Traumatic calcinosis cutis in a dialysis patient. Am J Kidney Dis 2004;44:e18-21.
- 55. Tristano AG, Villarroel JL, Rodríguez MA, Millan A. Calcinosis cutis universalis in a patient with systemic lupus erythematosus. Clin Rheumatol 2006:25:70-4.
- 56. Skidmore RA, Davis DA, Woosley JT, McCauliffe DP. Massive dystrophic calcinosis cutis secondary to chronic needle trauma. Cutis 1997;60:259-62.
- 57. Lateo S, Charlton F, Hudson M, Lawrence CM. Cutaneous calcification following liver transplantation. Clin Exp Dermatol 2005;30:484-6.
- 58. Hutchinson IF, Abel BJ, Susskind W. Idiopathic calcinosis cutis of the penis. Br J Dermatol 1980;102:341-3.
- 59. Woźniak F, Maślankiewicz B. Idiopathic calcinosis cutis of the scrotum and penis. Ann Univ Mariae Curie Sklodowska Med 1990;45:107-9.
- 60. Sánchez-Merino JM, Bouso-Montero M, Fernandez-Flores A, García-Alonso J. Idiopathic calcinosis cutis of the penis. J Am Acad Dermatol 2004;51(2 Suppl):S118-9.
- 61. Jamaleddine FN, Salman SM, Shbaklo Z, Kibbi AG, Zaynoun S. Idiopathic vulvar calcinosis: the counterpart of idiopathic scrotal calcinosis. Cutis 1988:41:273-5.
- 62. Valdatta L, Buoro M, Thione A, Mortarino C, Tuinder S, Fidanza C, *et al.* Idiopathic circumscripta calcinosis cutis of the knee. Dermatol Surg 2003;29:1222-4.
- 63. Aksoy HM, Ozdemir R, Karaaslan O, YO, Oruç M, Koçer U. Incidental idiopathic calcinosis cutis in a rhytidectomy patient. Dermatol Surg 2004;30:1145-7.
- 64. Swinehart JM, Golitz LE. Scrotal calcinosis. Dystrophic calcification of epidermoid cysts. Arch Dermatol 1982;118:985-8.
- 65. Wright S, Navsaria H, Leigh IM. Idiopathic scrotal calcinosis is idiopathic. J Am Acad Dermatol 1991;24:727-30.
- 66. Lammoglia JJ, Mericq V. Familial tumoral calcinosis caused by a novel FGF23 mutation: response

- to induction of tubular renal acidosis with aceta-zolamide and the non-calcium phosphate binder sevelamer. Horm Res 2009;71:178-84.
- Carmichael KD, Bynum JA, Evans EB. Familial tumoral calcinosis: a forty-year follow-up on one family. J Bone Joint Surg Am 2009;91:664-71.
- 68. Masi L, Gozzini A, Franchi A, Campanacci D, Amedei A, Falchetti A, et al. A novel recessive mutation of fibroblast growth factor-23 in tumoral calcinosis. J Bone Joint Surg Am 2009;91:1190-8.
- 69. Topaz O, Indelman M, Chefetz I, Geiger D, Metzker A, Altschuler Y, et al. A deleterious mutation in SAMD9 causes normophosphatemic familial tumoral calcinosis. Am J Hum Genet 2006;79:759-64.
- 70. Girad A. Sur la calcification hibernale. C R Soc Biol 1898;10:1013-5.
- 71. Duret MH. Tumours multiples et singulières des bourses séreuses (endotheliomes, peut-être d'origine parasitaire). Bull Mem Soc Anat (París) 1899;74:725-31.
- 72. Smack D, Norton SA, Fitzpatrick JE. Proposal for a pathogenesis-based classification of tumoral calcinosis. Int J Dermatol 1996;35:265-71.
- 73. Olsen KM, Chew FS. Tumoral calcinosis: pearls, polemics, and alternative possibilities. Radiographics 2006;26:871-85.
- 74. Wallace HJ. Calcinosis cutis? Old dermatomyositis. Proc R Soc Med 1964:57:317-9.
- 75. Sano T, Tate S, Ishikawa C. A case of Down"s syndrome associated with syringoma, milia, and subepidermal nodule [Abstract]. Jpn J Dermatol 1978;88:740. (in Japanese)
- 76. Bécuwe C, Roth B, Villedieu MH, Chouvet B, Kanitakis J, Claudy A. Milia-like idiopathic calcinosis cutis. Pediatr Dermatol 2004;21:483-5.
- 77. Daudén E, Oñate MJ. Calciphylaxis. Dermatol Clin 2008;26:557-68.
- 78. Ferreres JR, Marcoval J, Bordas X, Moreno A, Muniesa C, Prat C, et al. Calciphylaxis associated with alcoholic cirrhosis. J Eur Acad Dermatol Venereol 2006;20:599-601.
- 79. Khafif RA, Delima C, Silverberg A, Frankel R, Groopman J. Acute hyperparathyroidism with systemic calcinosis. Report of a case. Arch Intern Med 1989;149:681-4.
- 80. Mirza I, Chaubay D, Gunderia H, Shih W, El-Fanek H. An unusual presentation of calciphylaxis due to primary hyperparathyroidism. Arch Pathol Lab Med 2001;125:1351-3.
- 81. Akalin A, Kilincal H, Kiper H. Unusual case of calciphylaxis associated with primary hyperparathy-

- roidism without coexistent renal failure. Endocr Pract 2008;14:368-72.
- 82. Joukhadar R, Bright T. Calciphylaxis in primary hyperparathyroidism: a case report and brief review. South Med J 2009;102:318-21.
- 83. Mastruserio DN, Nguyen EQ, Nielsen T, Hessel A, Pellegrini AE. Calciphylaxis associated with metastatic breast carcinoma. J Am Acad Dermatol 1999;41:295-8.
- 84. Riegert-Johnson DL, Kaur JS, Pfeifer EA. Calciphylaxis associated with cholangiocarcinoma treated with low-molecular-weight heparin and vitamin K. Mayo Clin Proc 2001;76:749-52.
- 85. Kutlu NO, Aydin NE, Aslan M, Bulut T, Ozgen U. Malignant melanoma of the soft parts showing calciphylaxis. Pediatr Hematol Oncol 2003;20:141-6.
- 86. Bosler DS, Amin MB, Gulli F, Ozgen U. Unusual case of calciphylaxis associated with metastatic breast carcinoma. Am J Dermatopathol 2007;29:400-3.
- 87. Goyal S, Huhn KM, Provost TT. Calciphylaxis in a patient without renal failure or elevated parathyroid hormone: possible aetiological role of chemotherapy. Br J Dermatol 2000;143:1087-90.
- 88. Kalajian AH, Malhotra PS, Callen JP, Parker LP. Calciphylaxis with normal renal and parathyroid function: not as rare as previously believed. Arch Dermatol 2009;145:451-8.
- 89. Janigan DT, Hirsch DJ, Klassen GA, MacDonald AS. Calcified subcutaneous arterioles with infarcts of the subcutis and skin ("calciphylaxis") in chronic renal failure. Am J Kidney Dis 2000;35:588.
- 90. Weenig RH, Sewell LD, Davis MD, McCarthy JT, Pittelkow MR. Calciphylaxis: natural history, risk factor analysis, and outcome. J Am Acad Dermatol 2007;56:569-79.
- 91. Rogers NM, Teubner DJ, Coates PT. Calcific uremic arteriolopathy: advances in pathogenesis and treatment. Semin Dial 2007;20:150-7.
- 92. Mazhar AR, Johnson RJ, Gillen D, Stivelman JC, Ryan MJ, Davis CL, *et al*. Risk factors and mortality associated with calciphylaxis in end-stage renal disease. Kidney Int 2001;60:324-32.
- 93. Domínguez-Fernández I, Goíriz R, Pérez-Gala S, Fraga J, Fernández-Herrera J. Calcinosis cutis following extravasation of calcium salts. J Eur Acad Dermatol Venereol 2008;22:505-6.
- 94. Lee JH, Park HJ, Lee JY, Cho BK. Case of dystrophic calcinosis cutis in epidermal cyst arising from verrucous epidermal nevus. J Dermatol 2008;35:675-7.